

Case Report IJCA, Vol. 2, No. 3, Jul, 2016.25-28.



Familial hypercholesterolemia: A case report

Sima Rafieyian: Department of pediatric cardiology, Shahid Modares Hospital, Shahid Beheshti University of Medical Sciences, Tehran, Iran.

Shahla Roodpeyma: (*Corresponding author) Pediatric Cardiology Ward, Shahid Modares Hospital, Saadat Abad, Tehran, Iran. roodpeyma shahla@yahoo.com

Reza Shakeri: Department of pediatric cardiology, Shahid Modares Hospital, Shahid Beheshti University of Medical Sciences, Tehran, Iran.

Received: 23 March 2016 Accepted: 17 May 2016

Abstract

Familial hypercholesterolemia (FH) is a hereditary dislipidemia. Patients present with extremely high level of low-density lipoprotein cholesterol (LDL-C), which is due to mutation in the gene of LDL receptor. Homo-zygous patients (HoFH) whose incidence is 1 in 1.000.000 are at high risk of premature aortic valve stenosis, and coronary artery atherosclerosis. In homozygous individuals cardiovascular complications can occur in childhood. The current study presented a 12-year-old boy with HoFH who suffered from mild aortic stenosis, and right coronary artery atherosclerosis. The patient underwent a successful coronary artery stenting, and was discharged with pharmacologic therapy.

Keywords: Cardiovascular disease, Familial hypercholesterolemia, Homozygous form

Introduction

Familial hypercholesterolemia (FH) is a severe autosomal dominant disease. Patients with FH suffer from significant increase in low density lipoproteins (LDL-c) level. In some populations, the heterozygous form is as common as 1 in 300. The heterozygous situation is generally expressed in the pediatric age group and it is characterized by total and LDL-c levels of approximately 300 and 240 mg/dL respectively. Children and adolescents with the homozygous form of FH (HoFH) have total and LDL cholesterol in the range of 600 to 1.000 mg/dL and 450 to 850 mg/dL respectively (1). Homozygous form is very rare and affects 1 in 1.000.000 people in the world. European Society of Atherosclerosis suggested that the incidence of HoFH is 1 in 160 000 to 300 000 people (2). The disorder is characterized by severe and intractable hypercholesterolemia due to deficiency of functional LDL receptor or its ligand or processing proteins (3). Homozygous patients suffer from multiple xanthomas, and are at high risk for premature cardiovascular atherosclerosis in coronary arteries, aorta, and carotid arteries. Homozygous patients develop skin lesion as xanthoma by the age of 5 years and develop coronary artery disease between the ages of 10 and 20 years. These patients often develop aortic stenosis.

The aim of this article is to introduce a 12years old Iranian boy with HoFH which presented with multiple xanthoma and severe cardiovascular complications.

Case presentation

A 12-year-old boy with heart murmur was admitted for evaluation of cardiovascular disorders. In physical examination the general condition was good, the patient was acyanotic, well developed, and well nourished. Thrill was palpable at supra sternal notch. A grade 4/6 ejection systolic murmur was audible at upper right sternal border, and pulses were normal. There was multiple large xanthoma with diameter of 3 to 4 centimeter at the extensor surface of both elbows, both knees, and at the buttocks (Figure 1, Figure 2). The rest of physical examination was unremarkable. The Parents are first degree cousins; and are known cases of heterozygous hypercholesterolemia. The older brother of patient had died at 24 years of age due to sudden cardiac death. Laboratory tests including CBC, electrolytes, and liver function tests were normal. Chest X ray was normal. ECG showed normal sinus rhythm, left axis, and LVH. Echocardiography showed mild aortic stenosis with 37

A case of familial hypercholesterolemia

Table 1. Lipid profile before and after pharmacologic therapy						
Date	Triglyceride Mg/dL	Total cholesterol Mg/dL	LDL-c Mg/dL	HDL-c Mg/dL	VLDL-c Mg/dL	Atherogenic factor LDL: HDL
2015, Aug,13	151	1121	758	22	341	34.5
2015, Sep,19	82	749	654	22	73	29.7
2015, Nov,25	96	654	550	70	_	_

Apolipoprotein A-1= 61 mg/dL (normal= 104-202)

Apolipoprotein B-100= 401 mg/dL (normal= 60-133)

Lipoprotein a=122.8 mmol/L (cut off value for normal level < 75)

mm Hg pressure gradient between left ventricle and aorta, and other findings were normal. The results of lipid profile of patient are shown in Table 1. The physical examination and lipid profile were compatible with diagnosis of HoFH. Cardiac catheterization including coronary angiography was conducted; and showed mild aortic stenosis, two significant stenoses at right coronary artery, and 3 points of irregularity at left coronary artery. The patient underwent percutaneous coronary intervention, and stenoses of right coronary artery were relieved by stent implantation (Figs. 3 and 4). Pharmacologic treatment with vastatin and cholestyramine was started. One month after treatment, there was no significant decline in LDL-c. Treatment with lipid apheresis was recommended to parents, but they did not give consent to this therapy. The patient is under pharmacologic therapy and close follow-up.

Discussion

There are regional differences in the clinical, phenotype, and biochemical characteristics of FH (4,5). The report of seven-year follow-up of a Chinese child with HoFH showed that vascular involvement of heart gradually progressed to multivessels atheromathous plaque formation, cardiac dilatation due to severe mitral regurgitation, and severe stenosis of coronary arteries. The study also showed combined therapy of atrovastatin, ezetimibe, and probucol could not keep the LDL-c level below the target value, and could not prevent progressive cardiovascular disease throughout the study period (6). Zhao x et al reported a 17-yearold women with history of hypercholesterolemia since she was 2 years old. Angiocardiography showed triple vessel lesion and coarctation of aorta (7). Our patient developed aortic valve stenosis and coronary arteries involvement early in childhood and drug therapy was not able to reduce the LDL-c to desirable level. Patients with HoFH are

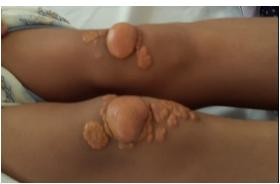

Fig. 1. Xanthoma lesion at extensor surface of knees.

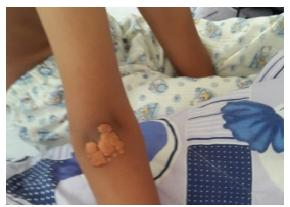

Fig. 2. Xanthoma lesion at extensor surface of elbows.

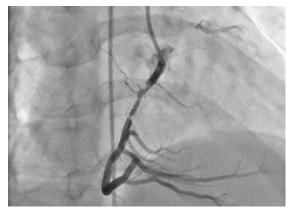

Fig. 3. Two points of stenosis at right coronary artery.

IJCA, Vol. 2, No. 3, Jul, 2016.25-28.

Fig. 4. Stent implantation revealed stenosis of right coronary artery.

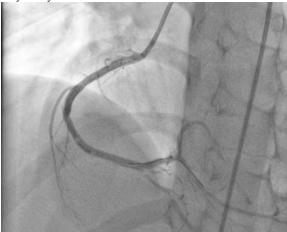

at extremely high risk for early myocardial infarction, which has been documented as early as 2 years of age and require very aggressive therapy. CT angiography is helpful for surveillance of the coronary atherosclerosis (8). Kaylkcloglu M, et al reported 17 (11 female, 6 male) HoFH Turkish patients between the years 2000-2013. Parents of 65% of patients had consanguineous marriage. The frequencies of presentations were as follow: xanthoma 59%, aortic valve pathology 59%, and coronary artery disease 59%, and carotid artery plaques 47%. They concluded that progressive atherosclerosis and aortic stenosis are due to delayed treatment with lipid apheresis (9). Parents of our case had consanguineous marriage and xanthoma was early clinical presentation followed by cardiovascular complications.

Pharmacologic reduction of LDL-c by using statin drugs is essential therapy for reducing the risk of cardiovascular disease. Bile acid sequestrants including cholesteramine or colestipol are usually prescribed in combination with statin. Ezetimibe reduces plasma LDL-c by blocking sterol absorption in enterocytes. There are not enough experiments with cholesterol- absorption inhibitors in children. The recent advents of new class of lipid-lowering agents provide new hope. These compounds including mipomersin, and lomitapid act by inhibiting apolipoprotein B synthesis. Apolipoprotein B is endogenous and its source is liver and genetic factors influence its level. The level of apolipoprotein B was very high in our patient. Monoclonal antibodies act by enhancing LDL catabolism. Lipoprotein apheresis is an effective treatment for patients with severe hypercholesterolemia who are resistant to the standard therapy. Lipoprotein apheresis is an exteracorporeal elimination technique, which specifically remove LDL-c from circulation. At present lipoprotein apheresis combined with high-dose statin and ezetimibe is the best available therapy for homozygous patients, and statin-refractory heterozygous individuals (10). Patients with HoFH do not respond to conventional antilipid therapy including statins; due to defective LDL receptors, therefore LDL apheresis is treatment of choice. However in order to prevent both the development of cardiovascular events and aortic stenosis, regular apheresis should be initiated before the age of 10 years (11). We could not try this treatment in our patient.

Conclusion

Children with skin xanthoma should be carefully evaluated for cardiovascular diseases. Appropriate intervention combined with drug therapy can reduce their ailments.

Conflicts of interest: None declared.

References

- Daniel SR. Coronary risk factors in children. Moss and Adams' heart disease in infants, children, and adolescents including the fetus and young adult. Allen HD, Driscoll DJ, Shaddy RE, Feltes TF. Eight Edition. Lippincott, Williams & Wilkins. Philadelphia 2013:1514-1548.
- Cuchel M, Bruckert E, Ginsberg HN. Homozygous familial hypercholesterolemia: new insight and guidance for clinicians to improve detection and clinical management (A position paper from the consensus panel on familial hypercholesterolemia of the European Atherosclerosis Society). Eur Heart J. 2014; 35(32): 2146-57.
- Liyanage KE, Burmet JR, Hooper AJ, van Bocloxmeer FM. Familial hypercholesterolemia: epidemiology, Neolithic origins and modern geographic distribution. Crit Rev Clin Lab Sci. 2011; 48(1):1-8.
- 4. Pimstone SN, Sun XM, du Souich C, Frohlich JJ, Hayden MR, Soutar AK. Phenotypic variation in heterozygous familial hypercholesterolemia: a comparison of Chinese patients with the same or similar mutations in the LDL receptor gene in China or Canada. Arterioscler Thrombo Vasc Biol. 1998; 18(2):309-15..
- Hu M, Lan W, Lam CW, Mak YT, Pang CP, Tomlinson B. Heterozygous familial hypercholesterolemia in Hong Kong Chinese: Study of 252 cases. Int J Cardiol. 2013; 10;167(3):762-7.
- 6. Jiang L, Gao F, Hu LB, Sun LY, Pan XD, Lin J, et al. Seven-year clinical follow-up of a Chinese homozygous familial hypercholesterolemia child with premature xanthomas and coronary artery disease: A need for early diagnosis and aggressive treatment. Int J Cardiol. 2014;177(1):188-91.
- Zhao X, Bu L, Qin S, Kong D, Fan B, Ge J. Early development of xanthoma and coronary disease in a young female with homozygous familial hypercholes-

terolemia. Int J Cardiol. 2014 Sep 1;176(1):e15-9.

- de Ferranti SD. Familial hypercholesterolemia in children and adolescents: A clinical perspective. J Clin Lipidol. 2015;9(5):S11-9.
- Kaylkcloglu M, Klsmal E, Can L, Payzin S. Long-term follow-up in patients with homozygous familial hypercholesterolemia; 13-year experience of a university hospital lipid clinic. Turk Kardiyol Dern Ars. 2014;

42(7): 599-611.

- Bláha V, Bláha M, Lánská M, Havel E, Vyroubal P, Zadák Z, et al. [Position of lipoprotein apheresis in present]. Vnitr Lek. 2014 Dec;61(11):958-64.
- Kaylkcloglu M. Homozygous familial hypercholesterolemia. Turk Kardiyol Dern Ars; 2014 Oct; 42 suppl 2: 19-31.